A color atlas of colorectal lesions

Compiled by Lawrence B. Cohen, MD
Department of Gastroenterology
Mount Sinai School of Medicine
New York, New York

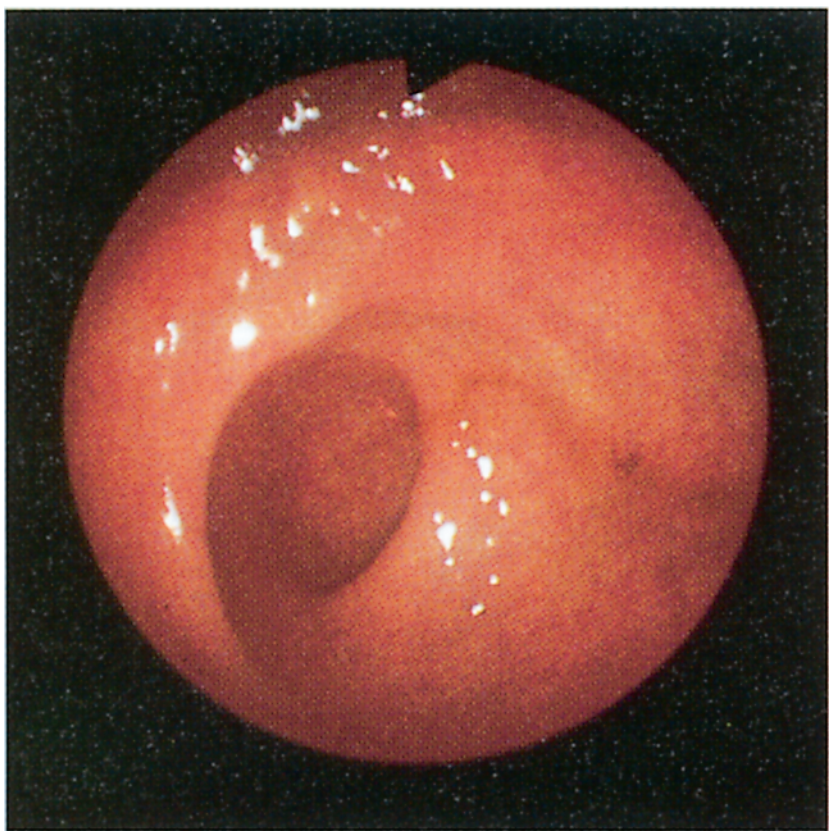

Normal rectal mucosa

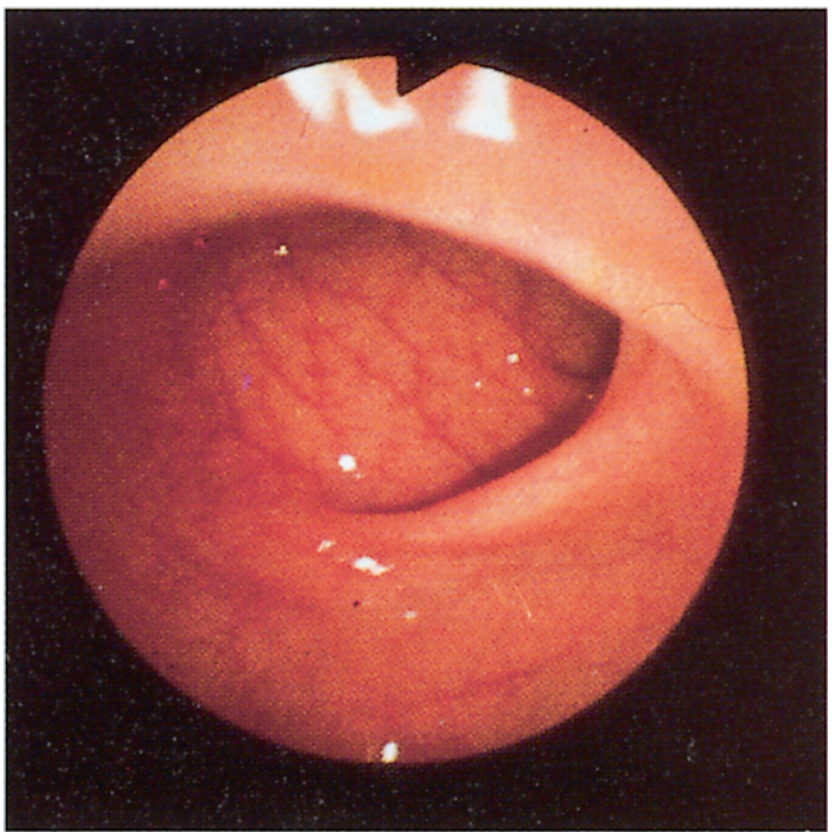

Normal sigmoid colon

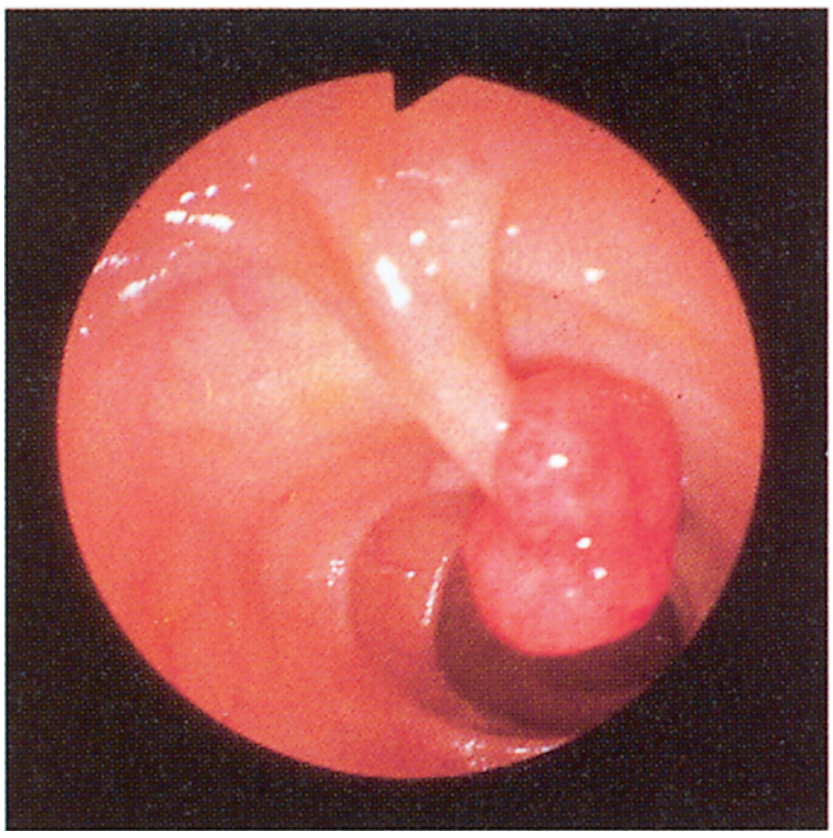

Adenomatous polyp with long pedicle

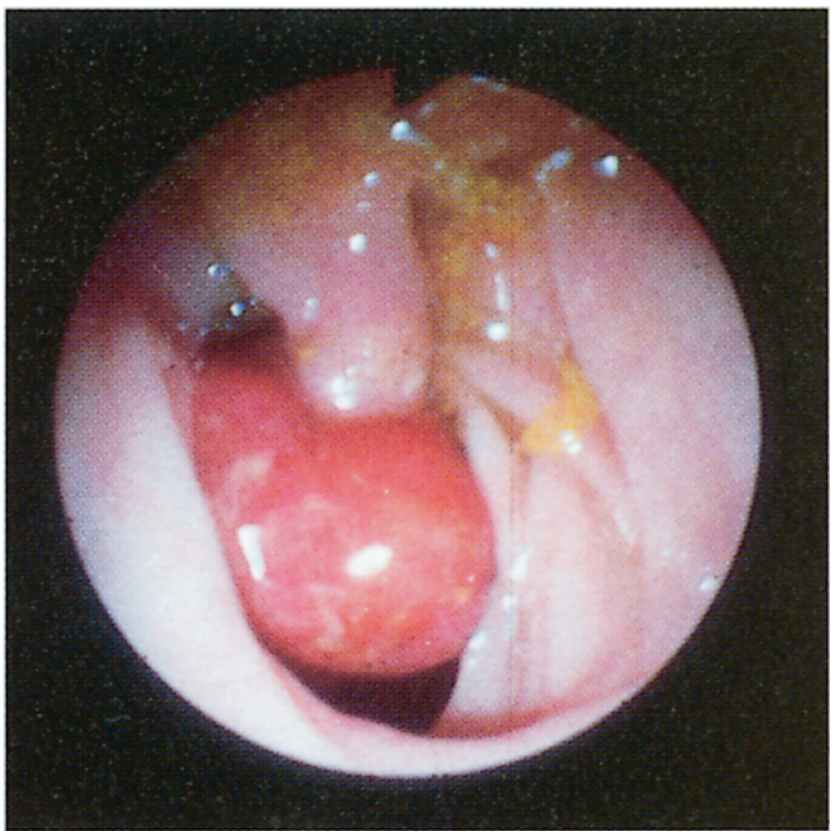

Another polyp

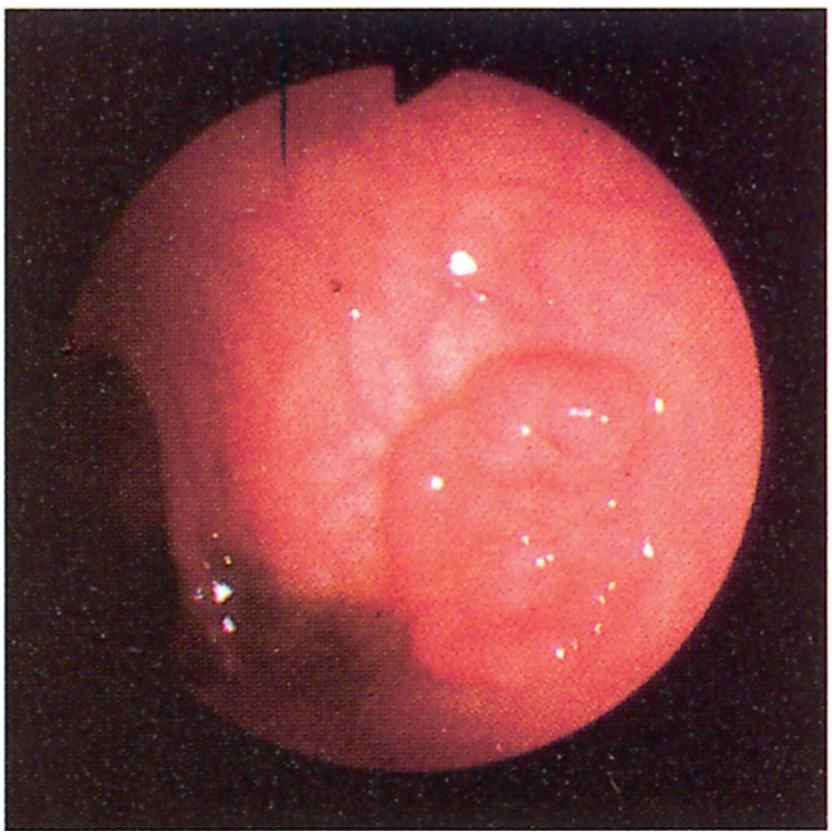

Another adenomatous sessile polyp

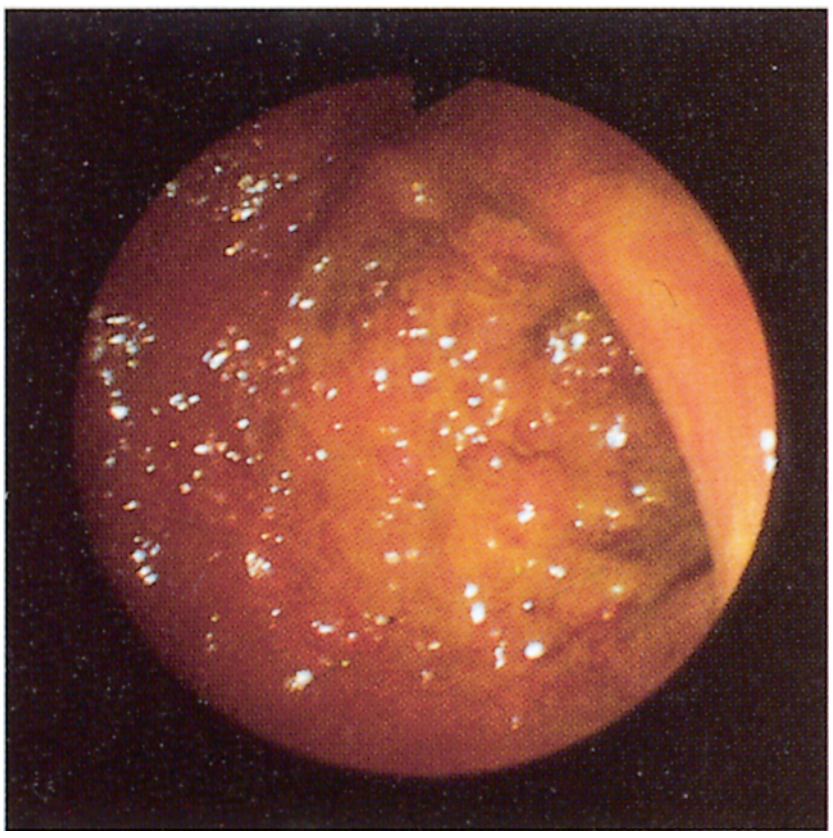

“Carpet”-like polyps

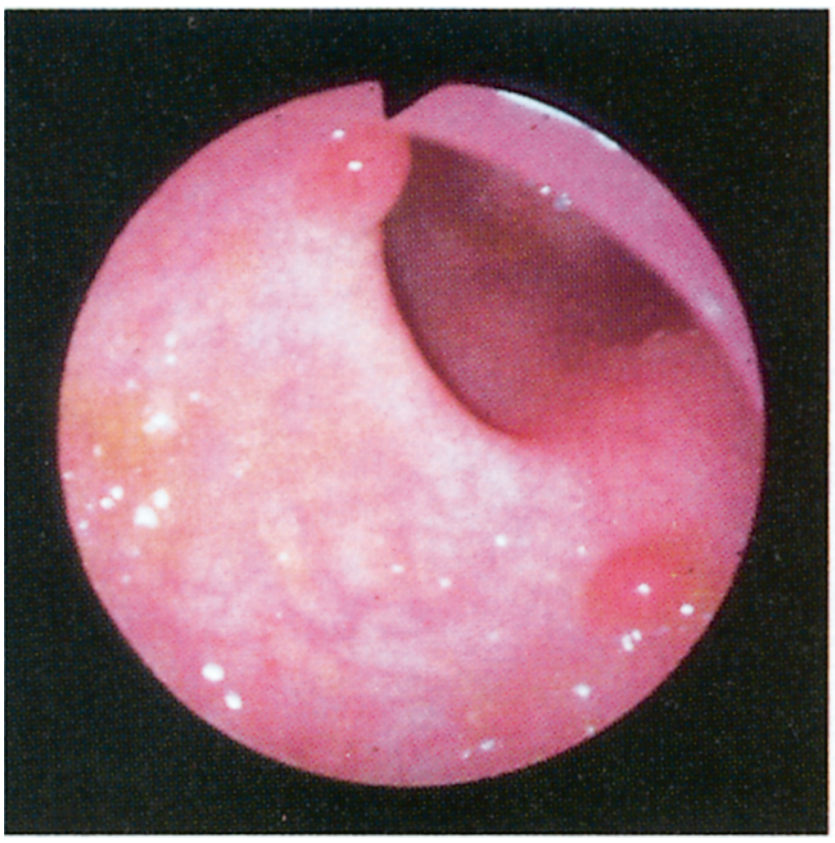

Small adenomas

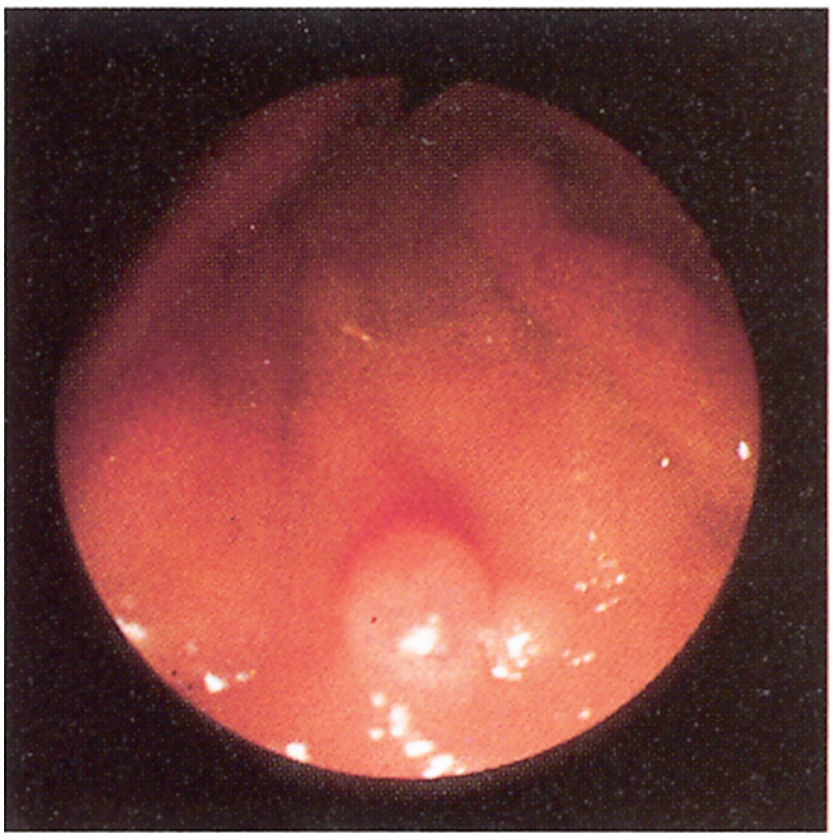

Nonadenomatous hyperplastic polyp

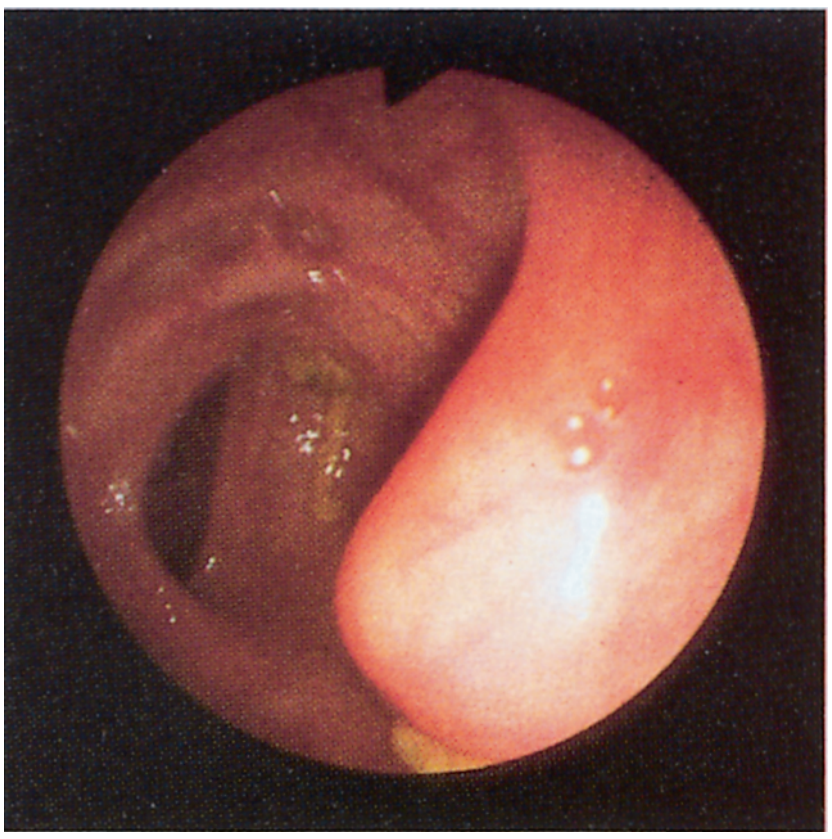

Lipoma

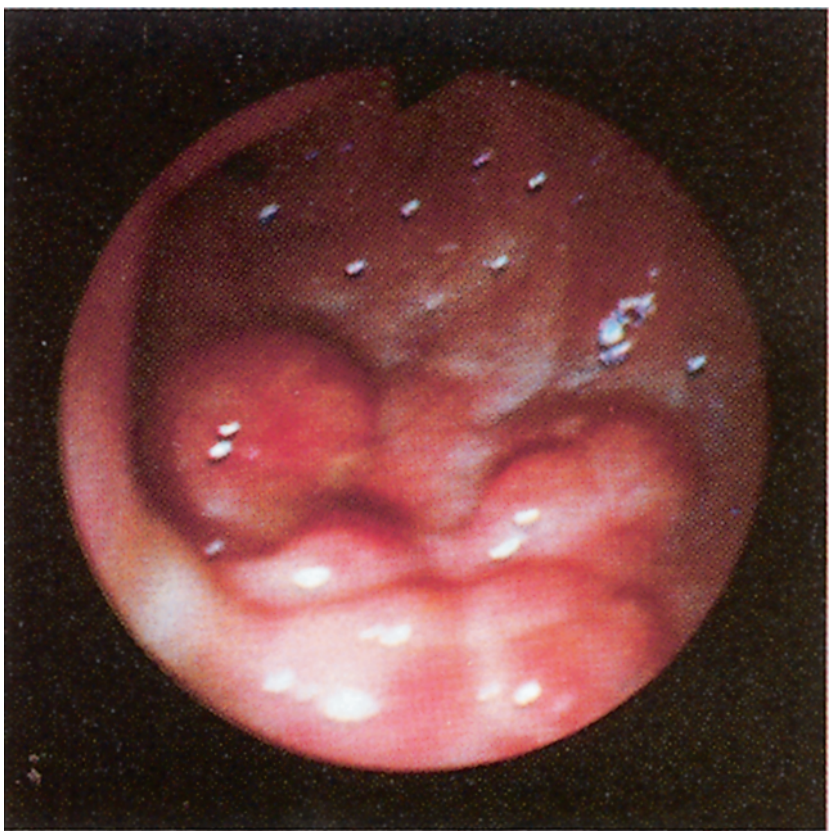

Pneumatosis cystoides

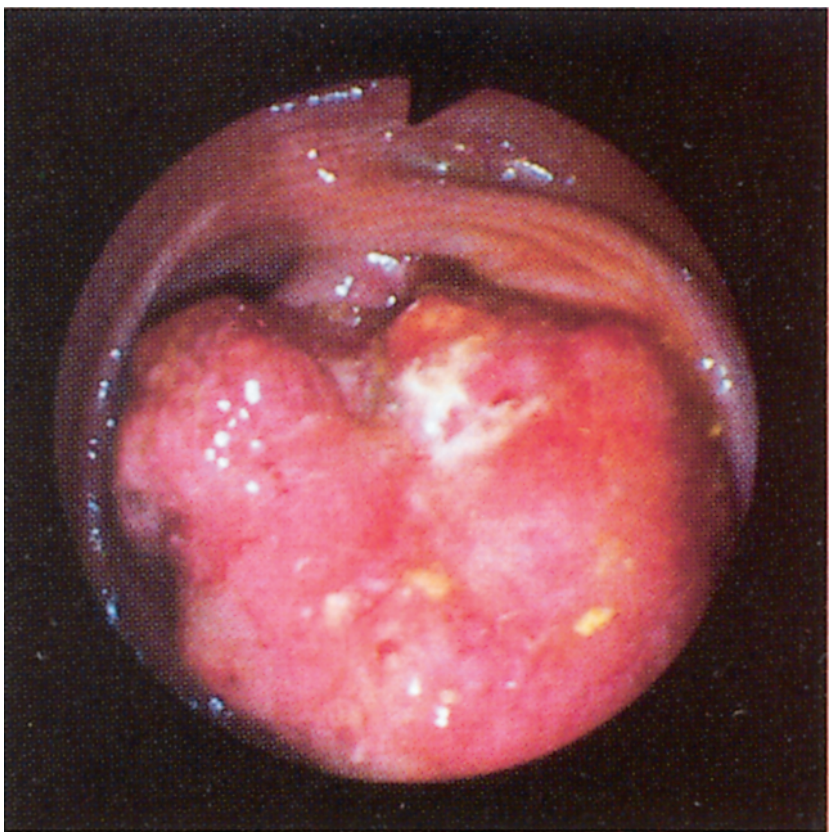

Bulky, polypoid adenocarcinomas

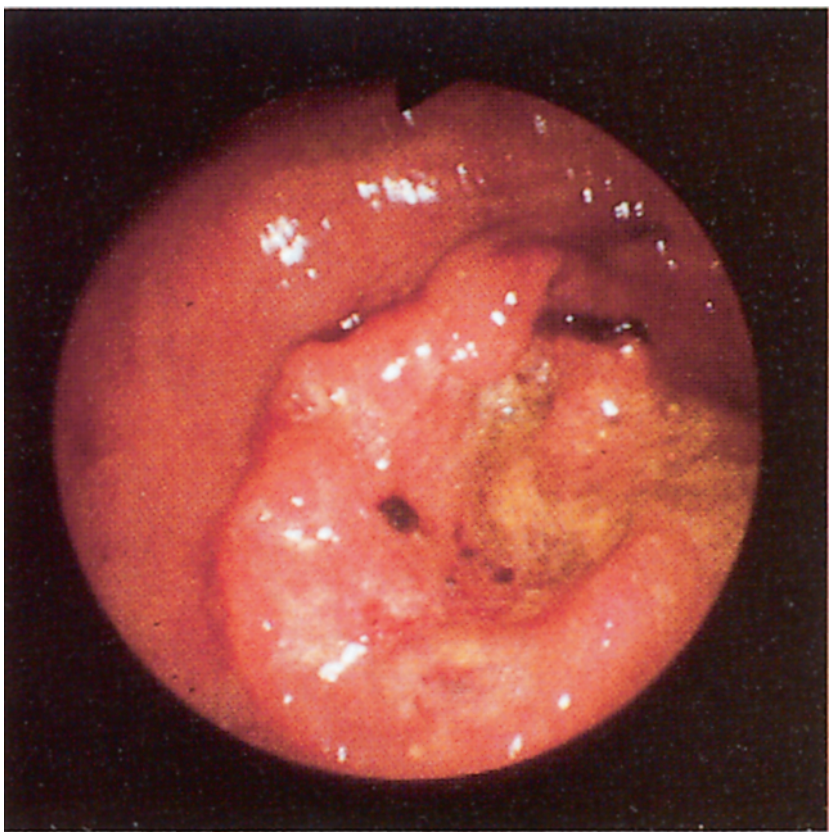

Flat, ulcerated adenocarcinoma

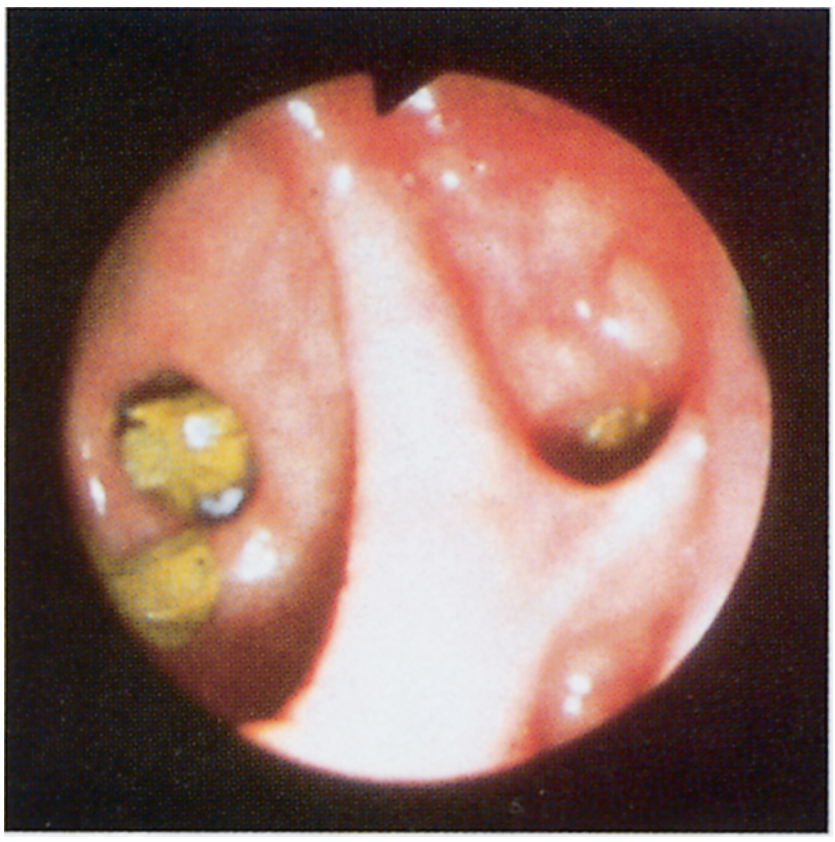

Diverticula

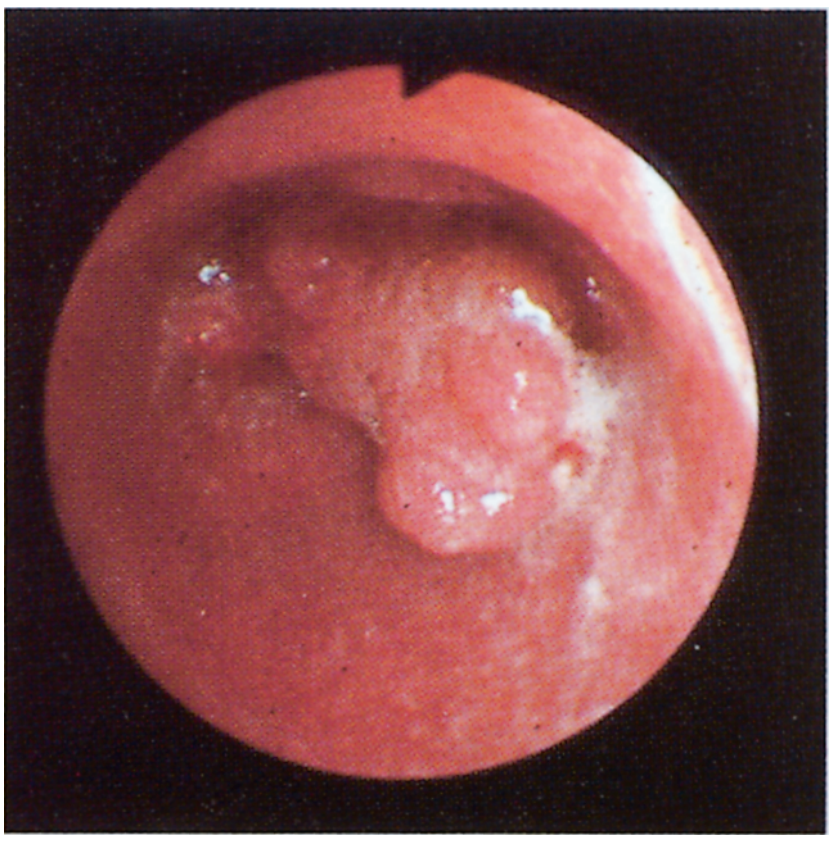

Scattered pseudopolyps

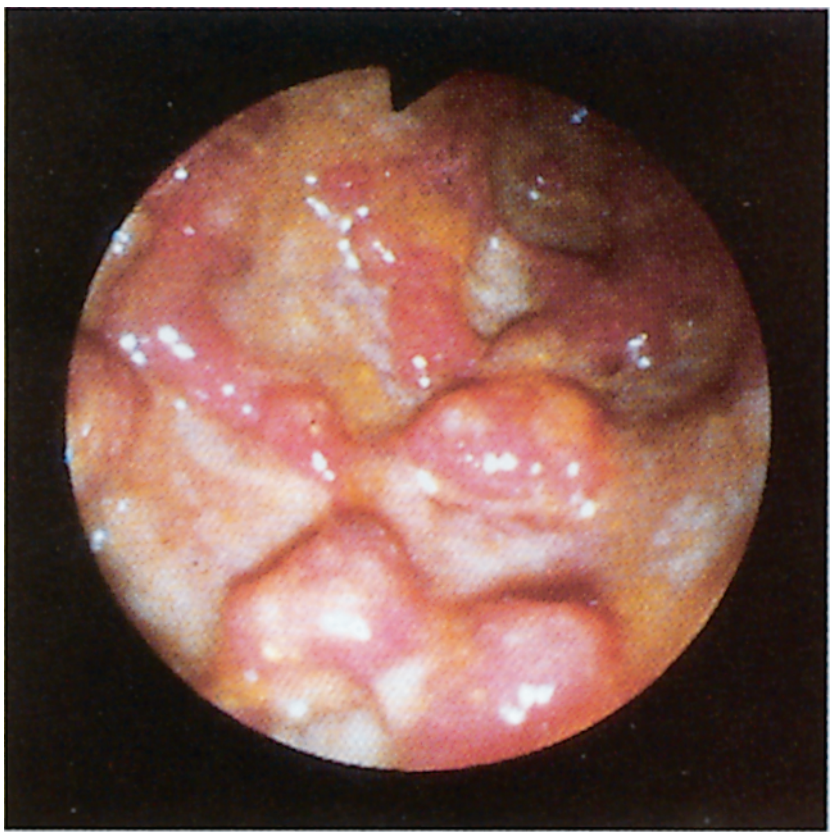

Clustered pseudopolyps

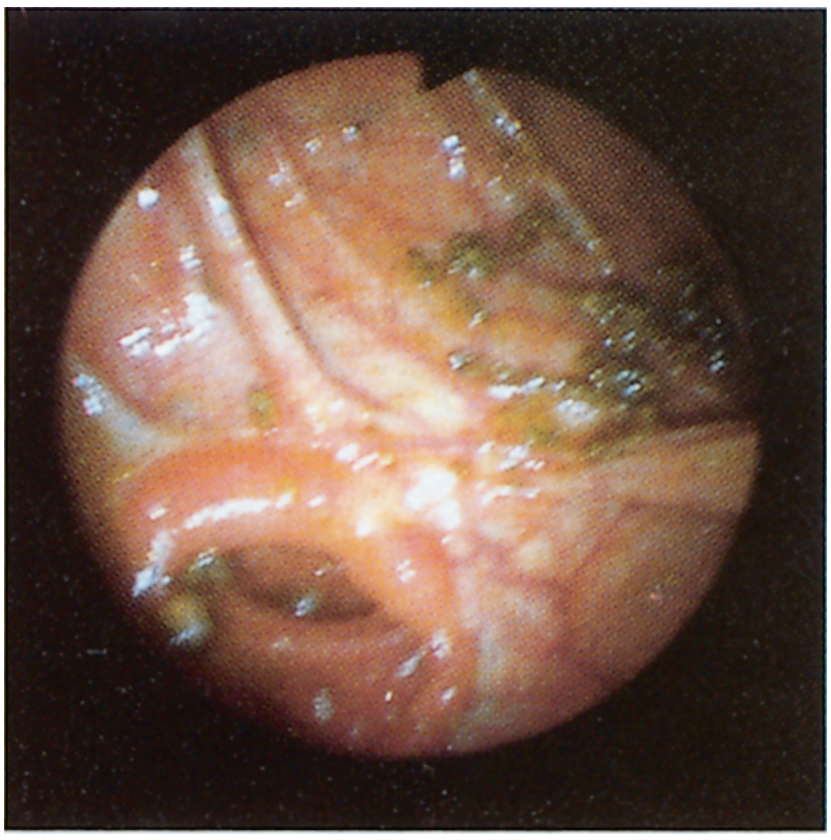

Surgical anastomosis

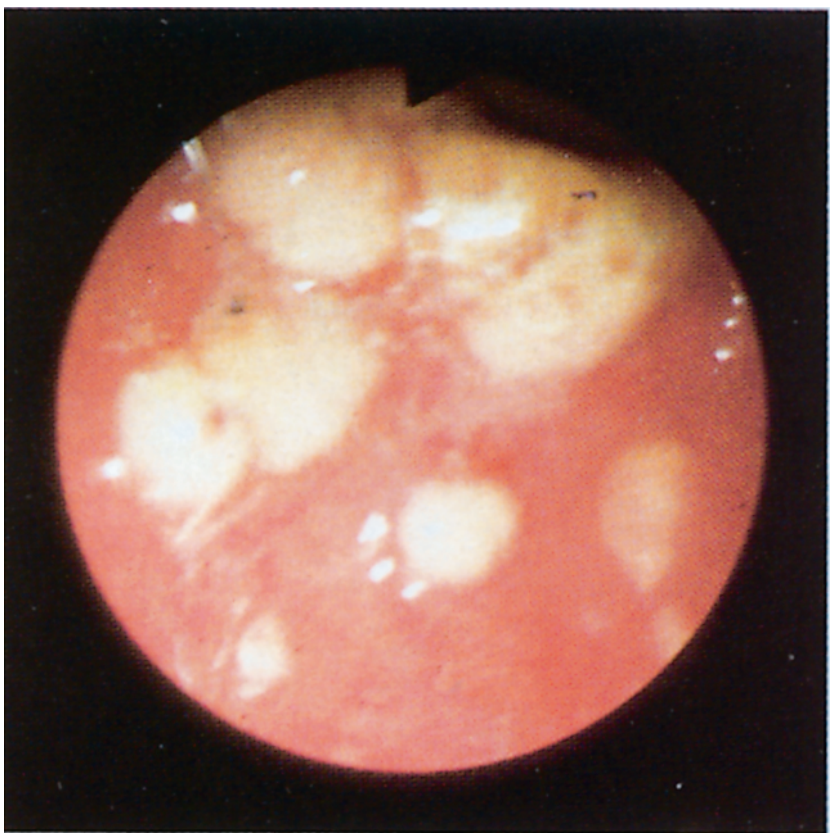

Antibiotic-associated colitis

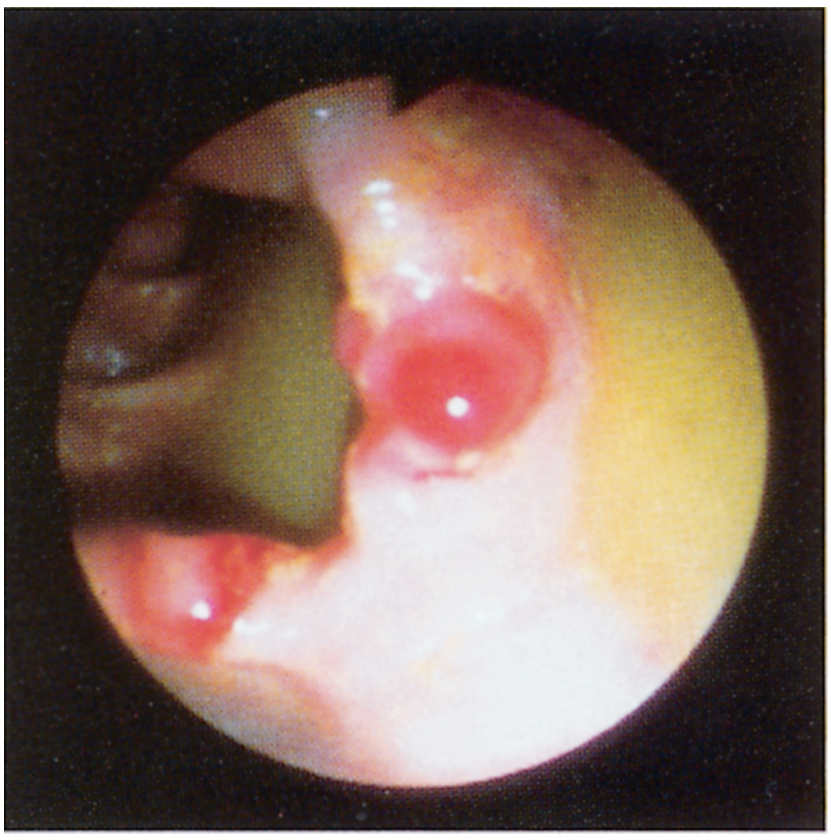

Colonic manifestations of
AIDS-cytomegalovirus colitis

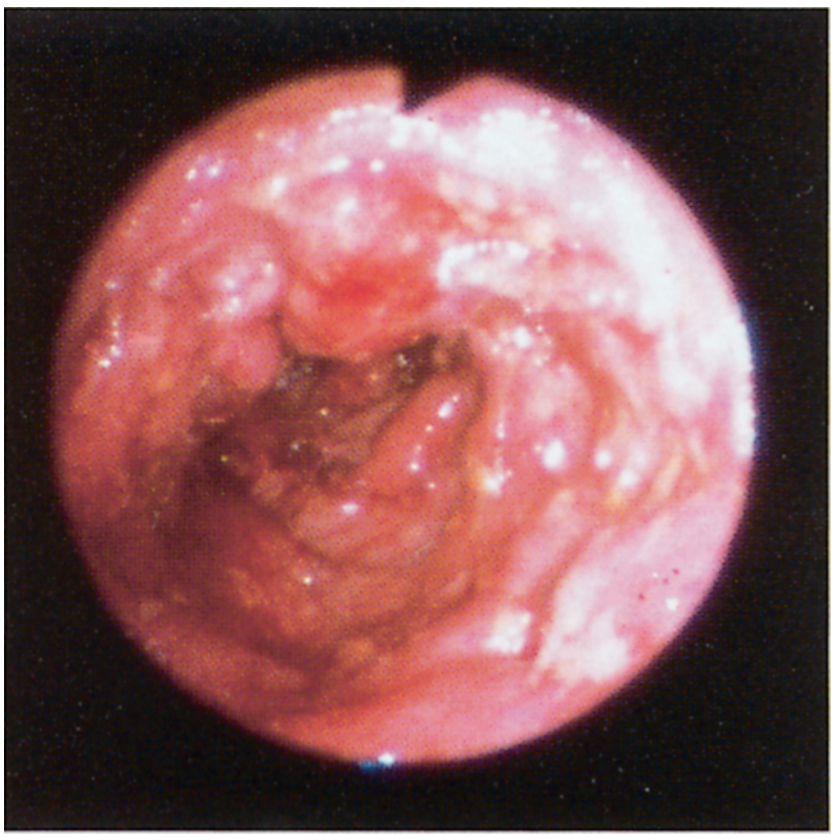

Excavating ulcers of CMV infection

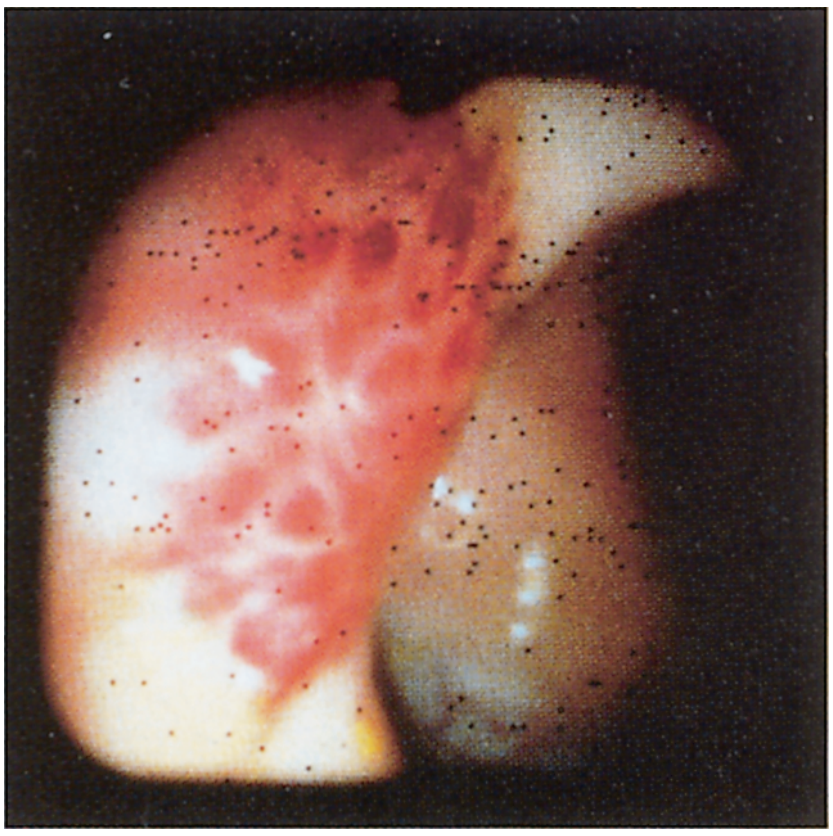

Submucosal Kaposi's sarcoma

Endoscopic photography courtesy of Lawrence B. Cohen, MD, Department of Gastroenterology, Mount Sinai School of Medicine, New York, New York